Basrah Journal Of Surgery

Original Article

Bas J Surg, December, 26, 2020

GLOBAL COMPARISON OF THE OUTCOME OF SURGICAL TECHNIQUES FOR SPONDYLODISCITIS

Jessica Burton[@], Thamer Hamdan^{*}, Bisola Ajayi[#], Mohsen Raza^{\$}, Angelo Fragkakis[&], Cristina Lupu[^], Timothy Bishop[®], Jason Bernard[!] & Darren Lui^{**}.

[®]MB,ChB student. *Professor of Orthopaedic Surgery at Basrah University, Visiting Professor at London Imperial College and Research Fellow as Saint George's Hospital London. [#]Orthopaedic and Spine Physician Associate. ^{\$}Orthopaedic Registrar. [&]Spine Fellow. [^]Spine CNS. [%]Orthopaedic Spinal Surgeon. [†]Orthopaedic Spinal Surgeon. Department of Trauma and Orthopaedics, Saint George's University Hospital, London, UK.

Abstract

Spondylodiscitis is an infection of the intervertebral disc and neighbouring bone. It is treated conservatively or surgically using a range of techniques.

The aim of this review is to determine whether the surgical techniques between different countries have an effect on clinical outcome: postoperative complications, relapse rate, treatment failure rate or mortality rate.

Many articles were screened using Ovid and Pubmed databases for studies pertaining to the surgical treatment of spondylodiscitis. Paediatric studies, tubercular/brucellar/fungal/postoperative infection and case reports were excluded from this review.

The results shows that no differences in the outcome of surgery between countries was found, and reasons for this along with solutions for moving forward with comparing surgical techniques worldwide are noted.

Key words: Spondylodiscitis, Surgery, Outcome, Comparison, Literature review.

Introduction

pondylodiscitis is a big umbrella term Othat covers spondylitis, discitis, and vertebral osteomyelitis. It is an infection vertebral body plus the neighbouring intervertebral disc. Haematogenous seeding is the most common route of infection but spread from adjacent infected sites and direct invasion are also possible¹. Once Spondylodiscitis has been diagnosed, though often this is a prolonged process¹, antibiotic therapy will begin and whether surgery or a more conservative approach is appropriate will be decided though there are no strict guidelines as to what technique treatment should implemented such as antibiotic duration, which antibiotics, surgery type or immobilisation type². This review only focuses on the difference between surgical techniques.

Methods

Literature Search

An electronic literature search of two online sources was done, Pubmed to find studies published within the last 10 years (January 2010 to January 2020) that are open access, and Ovid using 6 of their filters: Embase 1996 to 2020, Ovid MEDLINE ALL 1946 to January 31 2020, Global Health 1973 to 2020, PsycINFO 2002 to January 2020, Books@Ovid and Journals @Ovid Full Text. For both Pubmed and Ovid the search terms included; spondylodiscitis, vertebral osteomyelitis, discitis, osteodiscitis and also included 'surgery' or 'treatment'. About 1116 articles were found, but after deleting all duplicates, only 434 articles were included.

Selecting Studies

All 434 articles' title and abstract were screened according to the exclusion criteria (figure 1). The titles and abstracts were analysed using inclusion and exclusion criteria. Included studies were those mentioning the surgical treatment

of pyogenic spondylodiscitis in adult patients, prospective studies, case series and comparative studies. Any that mentioned tubercular, brucellar, fungal or spondylodiscitis postoperative were excluded along with case reports, reviews, meta analyses especially if they were non-specific about causative agents, paediatric patients were also excluded. Three hundred ninety five studies were excluded based on this criteria and 39 studies were included for full text assessment. A further 28 studies were excluded after reading the full articles as assessing the full text revealed one or more patients in each study with tubercular spondylodiscits, fungal spondylodiscitis, postoperative infection or the study was more of literature review. This left us with 11 for analysis of data on conservative and surgical treatment. See table I for studies selected for analysis and table II for their clinical data.

Figure 1: Articles screening method

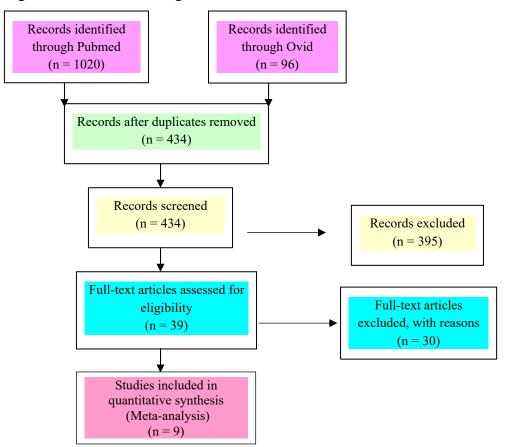

Table I³⁻¹¹: Studies selected for analysis

Author	Publication year	Country studied	Study design	Number of patients	Mean age	Sex (M:F)
Anagnostakos	2013	Germany	Retrospective	8	68.8	3:5
Arnold	2014	USA	Retrospective	94	55	66:28
Griffith-Jones	2018	UK	Retrospective	10	67	7:3
Hempelmann	2010	Germany	Retrospective	18	72	7:11
Lee	2016	Taiwan	Retrospective	54	60	42:12
Li	2017	China	Retrospective	14	57.4	9:5
Lin	2014	Taiwan	Retrospective	45	62.2	25:20
Tsai	2017	Taiwan	Retrospective	43	58.9	28:15
Valancius	2012	Denmark	Retrospective	117	61	66:51

Table II³⁻¹¹: Clinical data of selected studies

and year of publication publication publication positively positi			1 Sciccica Studi							
Anagstakos Th6-L3 4 weeks IV and 0 0 0 0 16.5	Author name	Infected	Antimicrobial	Post-operative	Relapse	Mortality	Mean			
Anagstakos 2013 2014 2015 2016 2017 2018 2019 2019 2019 2019 2019 2019 2019 2019		region range		complications		rate				
Anagstakos 2013	publication				lallure					
Surgery type	Anagatakaa	The La		0	0	0				
Surgery type One-five stage anterior-posterior stabilisation with Vancomycin-impregnated cancell bone grafts (4 had vertebral body replacement systems too)	•	1110-L3		0	0	0	16.5			
Done grafts (4 had vertebral body replacement systems too)		One/two stage		⊢ r stahilisation witl	⊢ h Vancomvcin₌im	nregnated	cancellous			
Comorbidities Unreported Effective option in spondylodiscitis treatment Conclusion Arnold Cervical- Lumbosacral Diabetes mellitus, Filty, abscess, IV drug use, renal disease, IV drug user Comorbidities Comorbid	Surgery type									
General conclusion Arnold Cervical- Cumbosacral and some had oral after Surgery type Spinal instrumentation with or without antimicrobial washout Comorbidities General conclusion General description or personal description Comorbidities Outside and investment and stabilisation and interbody fusion with iliac bone graft, orthose weeks post operatively Comorbidities Surgery type Outside and function and interbody fusion with iliac bone graft, orthose peripheral blood vessel issues General conclusion This is a doable procedure but the high morbidity and mortality poses it as a last choice comorbidities General conclusion General description and interbody fusion with iliac bone graft, orthose peripheral blood vessel issues General conclusion Cervical- Surgery type Comorbidities General conclusion There was no outcome differences between gram positive and gram negative bact spondylodiscitis patients Li C4-66 10-12 weeks IV 2 0 0 0 24.7 Surgery type One stage thorough debridement and reconstruction using titanium mesh filled variety and conclusion Comorbidities General conclusion There was no outcome differences between gram positive and gram negative bact treat spondylodiscitis patients Li C4-66 10-12 weeks IV 2 0 0 0 24.7 Surgery type One stage thorough debridement and reconstruction using titanium mesh filled variety spondylodiscitis patients Lin care conclusion Comorbidities General conclusion There was no outcome differences between gram positive and gram negative bact treat spondylodiscitis patients Lin care conclusion Comorbidities General conclusion Comorbidities Diabe	Comorbidities									
conclusion Arnold Cervical- Umbosacral oral after Surgery type Comorbidities Ceneral conclusion Griffith-Jones Surgery type Comorbidities Coneral conclusion Griffith-Jones Comorbidities Coneral conclusion Griffith-Jones Comorbidities Comorb										
Surgery type										
Surgery type Spinal instrumentation with or without antimicrobial washout Diabetes mellitus, HIV, abscess, IV drug use, renal disease, malignancy General Majority of patients having spinal instrumentations find treatment successful conclusion Griffith-Jones Unreported 2 weeks IV 0 0 0 0 0 6.0 Surgery type Percutaneous suction and irrigation Comorbidities General Beneficial as a less invasive treatment but not instead of a full operation when stabilisa and fixation is required Hempelmann 1712-S1 6-8 weeks IV 1 0 0 6 12.0 Surgery type Posterior debridement and stabilisation and interbody fusion with iliac bone graft, orthos weeks post operatively Comorbidities Surgery type Posterior debridement and stabilisation and interbody fusion with iliac bone graft, orthos weeks post operatively Comorbidities Hypertension, diabetes mellitus, cardiac disease, Renal failure, malignancy, lung diseperipheral blood vessel issues General This is a doable procedure but the high morbidity and mortality poses it as a last choice conclusion Lee Cervical 2 weeks IV and 8 11 8 54.0 Surgery type Anterior or posterior spinal surgery or combined Genorbidities General There was no outcome differences between gram positive and gram negative bact spondylodiscitis patients Li C4-C6 10-12 weeks IV 2 0 0 0 2.4.7 Surgery type One stage thorough debridement and reconstruction using titanium mesh filled valudlogous bone Comorbidities Comorbidities One stage thorough debridement and reconstruction using titanium mesh filled valudlogous bone Comorbidities Comorbidities Diabetes mellitus, hypertension, liver cirrhosis, renal disease, malignancy, CPOPO Surgery type Anterior debridement and interbody fusion followed by second stage open/percutane posterior pedicle screw fixation Comorbidities Diabetes mellitus, an line and the post of post	Arnold	Cervical-	Over 6 weeks IV	0	22	0	12.0			
Surgery type General Concribidities General Concribidities Surgery type Comorbidities Comorbidities Unreported 2 weeks IV 0 0 0 6.0 General Concribidities Unreported 2 weeks IV 0 0 0 6.0 General Concribidities Comorbidities Comorbidities Comorbidities Comorbidities Surgery type Posterior debridement and stabilisation and interbody fusion with iliac bone graft, orthos weeks post operatively Comorbidities Comorbidities General Conclusion Hypertension, diabetes mellitus, cardiac disease, Renal failure, malignancy, lung disepripheral blood vessel issues General Conclusion Lee Cervical- Lumbosacral Surgery type Anterior or posterior spinal surgery or combined Comorbidities Cervical- Comorbidities Comorbidities Comorbidities Comorbidities General Conclusion Lee Cervical- Lumbosacral The sea no outcome differences between gram positive and gram negative bacts spondylodiscitis patients Li C4-C6 10-12 weeks IV 2 0 0 24.7 Surgery type One stage through debridement and reconstruction using titanium mesh filled national conclusion Lin C4-C6 10-12 weeks IV 2 0 0 24.7 Surgery type One stage through debridement and reconstruction using titanium mesh filled national conclusion Comorbidities Comorbidities One stage through debridement and reconstruction using titanium mesh filled national conclusion Comorbidities One stage through debridement and reconstruction using titanium mesh filled national conclusion This surgical technique alongside chemotherapy is an effective and relatively safe method treat spondylodiscitis patients Comorbidities One stage through debridement and interbody fusion followed by second stage open/percutane posterior pedicle screw fixation Diabetes mellitus, renal disease, liver cirrhosis, renal disease, malignancy, COPD Percutaneous (not open) surgical method was a good choice for treating spondylodiscitis patients Comorbidities Diabetes mellitus, renal disease, liver cirrhosis, drug user Fercutaneous (not open) surgical method was a g	2014	Lumbosacral	and some had							
Comorbidities General Conclusion This is a doable procedure but the high morbidity and mortality poses it as a last choice conclusion Comorbidities General Conclusion This is a doable procedure but the high morbidity and mortality poses it as a last choice conclusion Lee Corroididities General Conclusion This is a doable procedure but the high morbidity and mortality poses it as a last choice conclusion Lee Corroididities Comorbidities General Conclusion This is a doable procedure but the high morbidity and mortality poses it as a last choice conclusion Lee Corroididities Comorbidities Alignancy, previous infection, Diabetes mellitus, Renal disease, IV drug user There was no outcome differences between gram positive and gram negative bacts spondylodiscitis patients Li C4-C6 Comorbidities Comorbidities Comorbidities Careral Condities This is a doable procedure but the high morbidity and mortality poses it as a last choice conclusion Lee Corroidididididididididididididididididid										
General conclusion Griffith-Jones 2018 Surgery type Percutaneous suction and irrigation Unreported General conclusion Hempelmann 2010 Th12-S1 Surgery type Posterior debridement and stabilisation and interbody fusion with iliac bone graft, orthos weeks post operatively Comorbidities General conclusion Hempelmann 2010 Th12-S1 Surgery type Posterior debridement and stabilisation and interbody fusion with iliac bone graft, orthos weeks post operatively Comorbidities Final and oxal for 4 Weeks Surgery type Posterior of debridement and stabilisation and interbody fusion with iliac bone graft, orthos weeks post operatively Comorbidities Final a doable procedure but the high morbidity and mortality poses it as a last choice described by the procedure but the high morbidity and mortality poses it as a last choice or posterior spinal surgery or combined Comorbidities General conclusion Lie Comorbidities Halian and the procedure but the high morbidity and mortality poses it as a last choice or posterior spinal surgery or combined Comorbidities Malignancy, previous infection, Diabetes mellitus, Renal disease, IV drug user There was no outcome differences between gram positive and gram negative bacts spondylodiscitis patients Li Comorbidities Ca-C6 Comorbidities Vidrug user, previous infection This surgical technique alongside chemotherapy is an effective and relatively safe metho treat spondylodiscitis Thoracic 4 weeks 5 3 3 0 2 24.0 Comorbidities Comorbidities Comorbidities Comorbidities Diabetes mellitus, hypertension, liver cirrhosis, renal disease, malignancy, COPD Percutaneous (not open) surgical method was a good choice for treating spondylodiscitis patients Lin Thoracic 4 weeks 5 3 3 0 2 2 12.0 Comorbidities Comorbidities Comorbidities Comorbidities Comorbidities Diabetes mellitus, renal disease, liver cirrhosis, renal disease, malignancy, COPD Percutaneous (not open) surgical method was a good choice for treating spondylodiscitis patients Comorbidities Comorbidities Comorbidities Diabetes mellitus, renal disease, l										
conclusion Griffith-Jones Surgery type Percutaneous suction and irrigation Comorbidities General Conclusion Thr2-S1 And oral for 4 Weeks Surgery type Posterior debridement and stabilisation and interbody fusion with iliac bone graft, orthos weeks post operatively Comorbidities General Conclusion Thr2-S1 And oral for 4 Weeks Surgery type Posterior debridement and stabilisation and interbody fusion with iliac bone graft, orthos weeks post operatively Comorbidities Hypertension, diabetes mellitus, cardiac disease, Renal failure, malignancy, lung diseperipheral blood vessel issues General Conclusion Lee Cervical- Cervical- Comorbidities Malignancy, previous infection, Diabetes mellitus, Renal disease, IV drug user General Comorbidities Malignancy, previous infection, Diabetes mellitus, Renal disease, IV drug user General Conclusion Three was no outcome differences between gram positive and gram negative bacts conclusion Li C4-C6 10-12 weeks IV 2 0 0 24.7 2017 Comorbidities Comorbidities No estage thorough debridement and reconstruction using titanium mesh filled valologous bone Comorbidities No estage thorough debridement and reconstruction using titanium mesh filled valologous bone Comorbidities No drug user, previous infection Comorbidities Com										
Unreported 2 weeks IV 0 0 0 0 6.0		Majority of patients having spinal instrumentations find treatment successful								
Surgery type Percutaneous suction and irrigation Comorbidities General conclusion Three Beneficial as a less invasive treatment but not instead of a full operation when stabilisa and fixation is required Hempelmann 2010 Three Beneficial as a less invasive treatment but not instead of a full operation when stabilisa and fixation is required Hempelmann 2010 Three Beneficial as a less invasive treatment but not instead of a full operation when stabilisation and interbody fusion with iliac bone graft, orthos weeks post operatively Comorbidities Hypertension, diabetes mellitus, cardiac disease, Renal failure, malignancy, lung diseaction disease peripheral blood vessel issues General This is a doable procedure but the high morbidity and mortality poses it as a last choice conclusion Lee Cervical 2 weeks IV and 8 11 8 54.0 Surgery type Anterior or posterior spinal surgery or combined Comorbidities Malignancy, previous infection, Diabetes mellitus, Renal disease, IV drug user General There was no outcome differences between gram positive and gram negative bact spondylodiscitis patients Carde 10-12 weeks IV 2 0 0 24.7 Surgery type One stage thorough debridement and reconstruction using titanium mesh filled valudogous bone Comorbidities IV drug user, previous infection Cemeral This surgical technique alongside chemotherapy is an effective and relatively safe metho treat spondylodiscitis Lin Thoracic 4 weeks 5 3 0 24.0 Candida Thoracic 4 weeks 5 3 0 24.0 Comorbidities Olabetes mellitus, hypertension, liver cirrhosis, renal disease, malignancy, COPD Cemeral Condition Percutaneous (not open) surgical method was a good choice for treating spondylodiscitis unit (compared to open) surgical method was a good choice for treating spondylodis with (compared to open) surgical method was a good choice for treating spondylodis with (compared to open) surgical method was a good choice for treating spondylodis with (compared to open) surgical method was a good choice for treating spondylodis with (compared to open)			0 1 0/							
Surgery type		Unreported	2 weeks IV	0	0	0	6.0			
Comorbidities Beneficial as a less invasive treatment but not instead of a full operation when stabilisation conclusion This is a doale procedure but the high morbidity and mortality poses it as a last choice conclusion This is a doale procedure but the high morbidity and mortality poses it as a last choice conclusion This is a doale procedure but the high morbidity and mortality poses it as a last choice conclusion This is a doale procedure but the high morbidity and mortality poses it as a last choice conclusion This is a doale procedure but the high morbidity and mortality poses it as a last choice conclusion This is a doale procedure but the high morbidity and mortality poses it as a last choice conclusion This is a doale procedure but the high morbidity and mortality poses it as a last choice conclusion This is a doale procedure but the high morbidity and mortality poses it as a last choice conclusion This is a doale procedure but the high morbidity and mortality poses it as a last choice conclusion This is a doale procedure but the high morbidity and mortality poses it as a last choice conclusion This is a doale procedure but the high morbidity and mortality poses it as a last choice conclusion This is a doale procedure but the high morbidity and mortality poses it as a last choice conclusion This is a doale procedure but the high morbidity and mortality poses it as a last choice This is a doale procedure but the high morbidity and mortality poses it as a last choice This is a doale procedure but the high morbidity and mortality poses it as a last choice This is a doale procedure but the high morbidity and mortality poses; it as a last choice This is a doale procedure but the high morbidity and mortality poses; it as a last choice This is a doale procedure but the high morbidity and mortality poses; it as a last choice This is a doale procedure but the high morbidity and mortality poses; it as a last choice This is a doale procedure but the high morbidity and mo		Doroutonoouo o	ustion and irrigation	<u> </u>						
Beneficial as a less invasive treatment but not instead of a full operation when stabilisation conclusion Third-St		·								
Conclusion And fixation is required Conclusion This Concept Conc										
Hempelmann 2010										
Surgery type Posterior debridement and stabilisation and interbody fusion with iliac bone graft, orthos weeks post operatively This is a doable procedure but the high morbidity and mortality poses it as a last choice conclusion Lee Cervical- 2 weeks IV and 8 11 8 54.0 Comorbidities Malignancy, previous infection, Diabetes mellitus, Renal disease, IV drug user General Conclusion Lee Cervical- 2 weeks IV and 8 11 8 54.0 Comorbidities Malignancy, previous infection, Diabetes mellitus, Renal disease, IV drug user General Conclusion C4-C6 10-12 weeks IV 2 0 0 0 24.7 Surgery type One stage thorough debridement and reconstruction using titanium mesh filled valudogous bone Comorbidities IV drug user, previous infection This surgical technique alongside chemotherapy is an effective and relatively safe metho treat spondylodiscitis treat spondylodiscitis Lin Thoracic- 2014 Lumbar Anterior debridement and interbody fusion followed by second stage open/percutane posterior pedicle screw fixation Comorbidities General Comorbidities Diabetes mellitus, hypertension, liver cirrhosis, renal disease, malignancy, COPD Percutaneous (not open) surgical method was a good choice for treating spondylodiscities Tasi Unreported 2-4 weeks 2 0 2 12.0 Unreported 2-4 weeks 2 0 2 12.0 Comorbidities General Condorbidities General Comorbidities Comorbidities General Comorbidities Comorbidities General Comorbidities Como				1	0	6	12.0			
Posterior debridement and stabilisation and interbody fusion with iliac bone graft, orthos weeks post operatively weeks post operatively Hypertension, diabetes mellitus, cardiac disease, Renal failure, malignancy, lung diseperipheral blood vessel issues General		2	and oral for 4				12.0			
weeks post operatively Hypertension, diabetes mellitus, cardiac disease, Renal failure, malignancy, lung diserperior dispersation of the peripheral blood vessel issues General This is a doable procedure but the high morbidity and mortality poses it as a last choice conclusion Lee Cervical- 2 weeks IV and 8 111 8 54.0 Lumbosacral 3 months oral 8 111 8 54.0 Comorbidities Malignancy, previous infection, Diabetes mellitus, Renal disease, IV drug user General There was no outcome differences between gram positive and gram negative bacts conclusion spondylodiscitis patients Li C4-C6 10-12 weeks IV 2 0 0 0 24.7 2017 Carry One stage thorough debridement and reconstruction using titanium mesh filled value autologous bone Comorbidities IV drug user, previous infection General This surgical technique alongside chemotherapy is an effective and relatively safe methot treat spondylodiscitis Lin Thoracic- 4 weeks 5 3 0 0 24.0 2014 Lumbar minimum Surgery type Anterior debridement and interbody fusion followed by second stage open/percutane posterior pedicle screw fixation Comorbidities Diabetes mellitus, hypertension, liver cirrhosis, renal disease, malignancy, COPD General Diabetes mellitus, phypertension, liver cirrhosis, renal disease, malignancy, COPD Percutaneous (not open) surgical method was a good choice for treating spondylodiscitis with (compared to open) little blood loss, short surgical time, less postsurgical pain good results. Tasi Unreported 2-4 weeks 2 0 2 12.0 Lumbar Diabetes mellitus, renal disease, liver cirrhosis, drug user General Those with early surgery showed better clinical outcomes than those in the study antibiotics alone but no outcome differences were between surgical techniques Therefore debridement with or without pedicle screw instrumentation, anterior debridement with or without pedicle screw instrumentation, anterior debriden with or without pedicle screw instrumentation, anterior debriden with or without pedicle screw instrumentation and polyperthic minumosuppression, tob			weeks							
Hypertension, diabetes mellitus, cardiac disease, Renal failure, malignancy, lung disease peripheral blood vessel issues This is a doable procedure but the high morbidity and mortality poses it as a last choice conclusion Lee	Surgery type	Posterior debridement and stabilisation and interbody fusion with iliac bone graft, orthosis 4								
General conclusion Lee Cervical- 2 weeks IV and 8 111 8 54.0 Surgery type Anterior or posterior spinal surgery or combined Comorbidities Malignancy, previous infection, Diabetes mellitus, spenal disease, IV drug user C4-C6 10-12 weeks IV 2 0 0 0 24.7 Surgery type One stage thorough debridement and reconstruction using titanium mesh filled valudogous bone Comorbidities IV drug user, previous infection Comorbidities IV drug user, previous infection General This surgical technique alongside chemotherapy is an effective and relatively safe metho conclusion treat spondylodiscitis Lin Thoracic- 4 weeks 5 3 0 0 24.0 Surgery type Anterior debridement and interbody fusion followed by second stage open/percutane posterior pedicle screw fixation Comorbidities Diabetes mellitus, hypertension, liver cirrhosis, renal disease, malignancy, COPD General Condities Diabetes mellitus, hypertension, liver cirrhosis, renal disease, malignancy, COPD General Condities Diabetes mellitus, hypertension, liver cirrhosis, renal disease, malignancy, COPD General Condities Diabetes mellitus, hypertension, liver cirrhosis, renal disease, malignancy, COPD General Condities Diabetes mellitus, hypertension, liver cirrhosis, grug user Tasi Unreported 2-4 weeks 2 0 2 12.0 Surgery type Early transforaminal lumbar or transversectomy thoracic approach and fusion Comorbidities Diabetes mellitus, renal disease, liver cirrhosis, drug user Those with early surgery showed better clinical outcomes than those in the study antibiotics alone but no outcome differences were between surgical techniques Cervical- Lumbosacral 15 9 7 12.0 Tasi Comorbidities Diabetes mellitus, malignancy, renal insufficiency, chronic back pain, polyarthr immunosuppression, tobacco abuse, alcohol abuse, intravenous drug abuse General Diifferent surgical techniques are all effective when needed		weeks post operatively								
This is a doable procedure but the high morbidity and mortality poses it as a last choice conclusion Cervical- Lumbosacral 2 weeks IV and 8 11 8 54.0 Anterior or posterior spinal surgery or combined Comorbidities Malignancy, previous infection, Diabetes mellitus, Renal disease, IV drug user General There was no outcome differences between gram positive and gram negative bacte spondylodiscitis patients Li C4-C6 10-12 weeks IV 2 0 0 0 24.7 2017 One stage thorough debridement and reconstruction using titanium mesh filled value autologous bone Comorbidities IV drug user, previous infection General This surgical technique alongside chemotherapy is an effective and relatively safe metho conclusion treat spondylodiscitis Lin Thoracic- 4 weeks 5 3 0 0 24.0 2014 Surgery type Anterior debridement and interbody fusion followed by second stage open/percutane posterior pedicle screw fixation Comorbidities Diabetes mellitus, hypertension, liver cirrhosis, renal disease, malignancy, COPD General Percutaneous (not open) surgical method was a good choice for treating spondylodisconclusion with (compared to open) surgical method was a good choice for treating spondylodisconclusion with (compared to open) surgical method was a good choice for treating spondylodisconclusion Tasi Unreported 2-4 weeks 2 0 2 12.0 2017 Surgery type Early transforaminal lumbar or transversectomy thoracic approach and fusion Diabetes mellitus, renal disease, liver cirrhosis, drug user General Those with early surgery showed better clinical outcomes than those in the study antibiotics alone but no outcome differences were between surgical techniques Valancius Cervical- 15 9 7 12.0 Surgery type Posterior debridement with or without pedicle screw instrumentation, anterior debriden with or without Comorbidities Diabetes mellitus, malignancy, renal insufficiency, chronic back pain, polyarthrimmunosuppression, tobacco abuse, alcohol abuse, intravenous drug abuse	Comorbidities									
Lee Cervical- 2 weeks IV and 3 months oral 4 months or a months oral 4 m										
Cervical-		I his is a doable	procedure but the	nigh morbidity and	mortality poses i	t as a last c	noice			
Surgery type		Comical	2 weeks IV and	0	11	0	E4.0			
Surgery type Comorbidities Malignancy, previous infection, Diabetes mellitus, Renal disease, IV drug user There was no outcome differences between gram positive and gram negative bacte spondylodiscitis patients Li C4-C6 10-12 weeks IV 2 0 0 24.7 Surgery type One stage thorough debridement and reconstruction using titanium mesh filled valudogous bone IV drug user, previous infection This surgical technique alongside chemotherapy is an effective and relatively safe methotoconclusion treat spondylodiscitis Lin Thoracic- Lumbar Minimum Anterior debridement and interbody fusion followed by second stage open/percutane posterior pedicle screw fixation Comorbidities Diabetes mellitus, hypertension, liver cirrhosis, renal disease, malignancy, COPD Percutaneous (not open) surgical method was a good choice for treating spondylodiscitis with (compared to open)little blood loss, short surgical time, less postsurgical pain good results. Tsai Unreported 2-4 weeks 2 0 2 12.0 Unreported 2-4 weeks 2 0 2 12.0 Surgery type Early transforaminal lumbar or transversectomy thoracic approach and fusion Diabetes mellitus, renal disease, liver cirrhosis, drug user Those with early surgery showed better clinical outcomes than those in the study antibiotics alone but no outcome differences were between surgical techniques Valancius Cervical- Lumboacral Diabetes mellitus, malignancy, renal insufficiency, chronic back pain, polyarthr immunosuppression, tobacco abuse, alcohol abuse, intravenous drug abuse General Different surgical techniques are all effective when needed				0	11	•	54.0			
Comorbidities Malignancy, previous infection, Diabetes mellitus, Renal disease, IV drug user There was no outcome differences between gram positive and gram negative bacte spondylodiscitis patients Li C4-C6 10-12 weeks IV 2 0 0 0 24.7 Surgery type One stage thorough debridement and reconstruction using titanium mesh filled valudogous bone IV drug user, previous infection IV drug user, previous infection This surgical technique alongside chemotherapy is an effective and relatively safe metho treat spondylodiscitis Lin Thoracic 4 weeks 5 3 0 24.0 Surgery type Anterior debridement and interbody fusion followed by second stage open/percutane posterior pedicle screw fixation Comorbidities Diabetes mellitus, hypertension, liver cirrhosis, renal disease, malignancy, COPD General Compared to open little blood loss, short surgical time, less postsurgical pain with (compared to open)little blood loss, short surgical time, less postsurgical pain good results. Tsai Unreported 2-4 weeks 2 0 2 12.0 Surgery type Early transforaminal lumbar or transversectomy thoracic approach and fusion Comorbidities Diabetes mellitus, renal disease, liver cirrhosis, drug user Those with early surgery showed better clinical outcomes than those in the study conclusion Valancius Cervical 15 9 7 12.0 Surgery type Posterior debridement with or without pedicle screw instrumentation, anterior debridement with or without Diabetes mellitus, malignancy, renal insufficiency, chronic back pain, polyarthr immunosuppression, tobacco abuse, alcohol abuse, intravenous drug abuse General Diiferent surgical techniques are all effective when needed				v or combined	<u> </u>	I	<u> </u>			
General conclusion Li C4-C6 10-12 weeks IV 2 0 0 24.7 Surgery type One stage thorough debridement and reconstruction using titanium mesh filled vautologous bone IV drug user, previous infection General conclusion This surgical technique alongside chemotherapy is an effective and relatively safe methor treat spondylodiscitis Lin Thoracic-					nal disease. IV dru	ja user				
Conclusion spondylodiscitis patients Li							e bacterial			
Li 2017 Surgery type	conclusion			• • • • • • • • • • • • • • • • • • •						
Surgery type One stage thorough debridement and reconstruction using titanium mesh filled autologous bone Comorbidities IV drug user, previous infection This surgical technique alongside chemotherapy is an effective and relatively safe method treat spondylodiscitis Lin Thoracic- 2014 Lumbar Anterior debridement and interbody fusion followed by second stage open/percutane posterior pedicle screw fixation Comorbidities Diabetes mellitus, hypertension, liver cirrhosis, renal disease, malignancy, COPD General Conclusion Percutaneous (not open) surgical method was a good choice for treating spondylodisc with (compared to open)little blood loss, short surgical time, less postsurgical pain of good results. Tsai 2017 Surgery type Early transforaminal lumbar or transversectomy thoracic approach and fusion Comorbidities Diabetes mellitus, renal disease, liver cirrhosis, drug user General Those with early surgery showed better clinical outcomes than those in the study antibiotics alone but no outcome differences were between surgical techniques Valancius Cervical- Lumbosacral Surgery type Posterior debridement with or without pedicle screw instrumentation, anterior debridem with or without Comorbidities Diabetes mellitus, malignancy, renal insufficiency, chronic back pain, polyarthr immunosuppression, tobacco abuse, alcohol abuse, intravenous drug abuse General Different surgical techniques are all effective when needed		C4-C6	10-12 weeks IV	2	0	0	24.7			
autologous bone Comorbidities IV drug user, previous infection General This surgical technique alongside chemotherapy is an effective and relatively safe metho conclusion treat spondylodiscitis Lin Thoracic- 4 weeks 5 3 0 0 24.0 2014 Lumbar Minimum Surgery type Anterior debridement and interbody fusion followed by second stage open/percutane posterior pedicle screw fixation Comorbidities Diabetes mellitus, hypertension, liver cirrhosis, renal disease, malignancy, COPD General Percutaneous (not open) surgical method was a good choice for treating spondylodisc with (compared to open)little blood loss, short surgical time, less postsurgical pain of good results. Tsai Unreported 2-4 weeks 2 0 2 12.0 Surgery type Early transforaminal lumbar or transversectomy thoracic approach and fusion Comorbidities Diabetes mellitus, renal disease, liver cirrhosis, drug user General Those with early surgery showed better clinical outcomes than those in the study conclusion antibiotics alone but no outcome differences were between surgical techniques Cervical-Lumbosacral 15 9 7 12.0 Surgery type Posterior debridement with or without pedicle screw instrumentation, anterior debridem with or without Comorbidities Diabetes mellitus, malignancy, renal insufficiency, chronic back pain, polyarthrimmunosuppression, tobacco abuse, alcohol abuse, intravenous drug abuse General Different surgical techniques are all effective when needed	2017									
Comorbidities IV drug user, previous infection General conclusion This surgical technique alongside chemotherapy is an effective and relatively safe metho treat spondylodiscitis Lin Thoracic- 4 weeks 5 3 0 24.0 Lumbar minimum Anterior debridement and interbody fusion followed by second stage open/percutane posterior pedicle screw fixation Comorbidities Diabetes mellitus, hypertension, liver cirrhosis, renal disease, malignancy, COPD General Percutaneous (not open) surgical method was a good choice for treating spondylodisc with (compared to open)little blood loss, short surgical time, less postsurgical pain of good results. Tsai Unreported 2-4 weeks 2 0 2 12.0 Surgery type Early transforaminal lumbar or transversectomy thoracic approach and fusion Comorbidities Diabetes mellitus, renal disease, liver cirrhosis, drug user General Those with early surgery showed better clinical outcomes than those in the study antibiotics alone but no outcome differences were between surgical techniques Valancius Cervical- 15 9 7 12.0 Surgery type Posterior debridement with or without pedicle screw instrumentation, anterior debriden with or without Comorbidities Diabetes mellitus, malignancy, renal insufficiency, chronic back pain, polyarthrimmunosuppression, tobacco abuse, alcohol abuse, intravenous drug abuse General Different surgical techniques are all effective when needed	Surgery type			nt and reconstruc	ction using titan	ium mesh	filled with			
This surgical technique alongside chemotherapy is an effective and relatively safe metho treat spondylodiscitis Lin Thoracic- 4 weeks 5 3 0 24.0 Lumbar minimum Surgery type Anterior debridement and interbody fusion followed by second stage open/percutane posterior pedicle screw fixation Comorbidities Diabetes mellitus, hypertension, liver cirrhosis, renal disease, malignancy, COPD General Conclusion With (compared to open) surgical method was a good choice for treating spondylodisc with (compared to open)little blood loss, short surgical time, less postsurgical pain of good results. Tsai Unreported 2-4 weeks 2 0 2 12.0 Surgery type Early transforaminal lumbar or transversectomy thoracic approach and fusion Comorbidities Diabetes mellitus, renal disease, liver cirrhosis, drug user General Those with early surgery showed better clinical outcomes than those in the study antibiotics alone but no outcome differences were between surgical techniques Valancius Cervical- 15 9 7 12.0 Surgery type Posterior debridement with or without pedicle screw instrumentation, anterior debridem with or without Comorbidities Diabetes mellitus, malignancy, renal insufficiency, chronic back pain, polyarthrimmunosuppression, tobacco abuse, alcohol abuse, intravenous drug abuse General Different surgical techniques are all effective when needed										
conclusion Lin 2014 Lumbar Thoracic- 2014 Lumbar Anterior debridement and interbody fusion followed by second stage open/percutane posterior pedicle screw fixation Comorbidities Diabetes mellitus, hypertension, liver cirrhosis, renal disease, malignancy, COPD General conclusion Tsai 2017 Surgery type Early transforaminal lumbar or transversectomy thoracic approach and fusion Comorbidities Diabetes mellitus, renal disease, liver cirrhosis, drug user General Comorbidities Diabetes mellitus, renal disease, liver cirrhosis, drug user General Comorbidities Those with early surgery showed better clinical outcomes than those in the study antibiotics alone but no outcome differences were between surgical techniques Valancius 2012 Surgery type Posterior debridement with or without pedicle screw instrumentation, anterior debriden with or without Comorbidities Diabetes mellitus, malignancy, renal insufficiency, chronic back pain, polyarthr immunosuppression, tobacco abuse, alcohol abuse, intravenous drug abuse General Different surgical techniques are all effective when needed		IV drug user, pr	evious infection							
Lin 2014				cnemotherapy is a	in effective and re	latively safe	method to			
Surgery type Anterior debridement and interbody fusion followed by second stage open/percutane posterior pedicle screw fixation Comorbidities Diabetes mellitus, hypertension, liver cirrhosis, renal disease, malignancy, COPD General Percutaneous (not open) surgical method was a good choice for treating spondylodist with (compared to open)little blood loss, short surgical time, less postsurgical pain of good results. Tsai Unreported 2-4 weeks 2 0 2 12.0 Surgery type Early transforaminal lumbar or transversectomy thoracic approach and fusion Comorbidities Diabetes mellitus, renal disease, liver cirrhosis, drug user General Those with early surgery showed better clinical outcomes than those in the study antibiotics alone but no outcome differences were between surgical techniques Valancius Cervical 15 9 7 12.0 Surgery type Posterior debridement with or without pedicle screw instrumentation, anterior debridement with or without Comorbidities Diabetes mellitus, malignancy, renal insufficiency, chronic back pain, polyarthrimmunosuppression, tobacco abuse, alcohol abuse, intravenous drug abuse General Different surgical techniques are all effective when needed				E	١ ٥	_	24.0			
Surgery type Anterior debridement and interbody fusion followed by second stage open/percutane posterior pedicle screw fixation Comorbidities Diabetes mellitus, hypertension, liver cirrhosis, renal disease, malignancy, COPD General Percutaneous (not open) surgical method was a good choice for treating spondylodise with (compared to open)little blood loss, short surgical time, less postsurgical pain with good results. Tsai Unreported 2-4 weeks 2 0 2 12.0 Surgery type Early transforaminal lumbar or transversectomy thoracic approach and fusion Comorbidities Diabetes mellitus, renal disease, liver cirrhosis, drug user General Those with early surgery showed better clinical outcomes than those in the study antibiotics alone but no outcome differences were between surgical techniques Valancius Cervical 15 9 7 12.0 Surgery type Posterior debridement with or without pedicle screw instrumentation, anterior debridem with or without Comorbidities Diabetes mellitus, malignancy, renal insufficiency, chronic back pain, polyarthr immunosuppression, tobacco abuse, alcohol abuse, intravenous drug abuse General Different surgical techniques are all effective when needed				5	3	0	24.0			
Comorbidities Diabetes mellitus, hypertension, liver cirrhosis, renal disease, malignancy, COPD General Percutaneous (not open) surgical method was a good choice for treating spondylodise with (compared to open)little blood loss, short surgical time, less postsurgical pain of good results. Tsai Unreported 2-4 weeks 2 0 2 12.0 Surgery type Early transforaminal lumbar or transversectomy thoracic approach and fusion Comorbidities Diabetes mellitus, renal disease, liver cirrhosis, drug user General Those with early surgery showed better clinical outcomes than those in the study conclusion antibiotics alone but no outcome differences were between surgical techniques Valancius Cervical 15 9 7 12.0 Surgery type Posterior debridement with or without pedicle screw instrumentation, anterior debrident with or without Comorbidities Diabetes mellitus, malignancy, renal insufficiency, chronic back pain, polyarthr immunosuppression, tobacco abuse, alcohol abuse, intravenous drug abuse General Different surgical techniques are all effective when needed				ody fusion follows	d by second sta	ge open/per	rcutaneous			
Comorbidities Diabetes mellitus, hypertension, liver cirrhosis, renal disease, malignancy, COPD General Percutaneous (not open) surgical method was a good choice for treating spondylodisc with (compared to open)little blood loss, short surgical time, less postsurgical pain of good results. Tsai Unreported 2-4 weeks 2 0 2 12.0 Surgery type Early transforaminal lumbar or transversectomy thoracic approach and fusion Comorbidities Diabetes mellitus, renal disease, liver cirrhosis, drug user General Those with early surgery showed better clinical outcomes than those in the study antibiotics alone but no outcome differences were between surgical techniques Valancius Cervical 15 9 7 12.0 Surgery type Posterior debridement with or without pedicle screw instrumentation, anterior debrident with or without Comorbidities Diabetes mellitus, malignancy, renal insufficiency, chronic back pain, polyarthr immunosuppression, tobacco abuse, alcohol abuse, intravenous drug abuse General Different surgical techniques are all effective when needed	cuigory type			ay labidii lollowe	Journa sta	as aboutbe	Jatanoous			
General conclusion Percutaneous (not open) surgical method was a good choice for treating spondylodisc with (compared to open)little blood loss, short surgical time, less postsurgical pain of good results. Tsai Unreported 2-4 weeks 2 0 2 12.0 Surgery type Early transforaminal lumbar or transversectomy thoracic approach and fusion Diabetes mellitus, renal disease, liver cirrhosis, drug user General Those with early surgery showed better clinical outcomes than those in the study conclusion antibiotics alone but no outcome differences were between surgical techniques Valancius Cervical 15 9 7 12.0 Surgery type Posterior debridement with or without pedicle screw instrumentation, anterior debriden with or without Comorbidities Diabetes mellitus, malignancy, renal insufficiency, chronic back pain, polyarthr immunosuppression, tobacco abuse, alcohol abuse, intravenous drug abuse General Different surgical techniques are all effective when needed	Comorbidities	 		ver cirrhosis. renal	disease, malignar	ncy, COPD				
conclusion with (compared to open)little blood loss, short surgical time, less postsurgical pain of good results. Tsai Unreported 2-4 weeks 2 0 2 12.0 Surgery type Early transforaminal lumbar or transversectomy thoracic approach and fusion Comorbidities Diabetes mellitus, renal disease, liver cirrhosis, drug user General Those with early surgery showed better clinical outcomes than those in the study antibiotics alone but no outcome differences were between surgical techniques Valancius Cervical 15 9 7 12.0 Surgery type Posterior debridement with or without pedicle screw instrumentation, anterior debriden with or without Comorbidities Diabetes mellitus, malignancy, renal insufficiency, chronic back pain, polyarthr immunosuppression, tobacco abuse, alcohol abuse, intravenous drug abuse General Different surgical techniques are all effective when needed	General									
Tsai 2017 Surgery type Early transforaminal lumbar or transversectomy thoracic approach and fusion Comorbidities Diabetes mellitus, renal disease, liver cirrhosis, drug user General Conclusion Those with early surgery showed better clinical outcomes than those in the study antibiotics alone but no outcome differences were between surgical techniques Valancius Cervical Lumbosacral Surgery type Posterior debridement with or without pedicle screw instrumentation, anterior debriden with or without Comorbidities Diabetes mellitus, malignancy, renal insufficiency, chronic back pain, polyarthr immunosuppression, tobacco abuse, alcohol abuse, intravenous drug abuse General Different surgical techniques are all effective when needed	conclusion									
Surgery type Early transforaminal lumbar or transversectomy thoracic approach and fusion Comorbidities Diabetes mellitus, renal disease, liver cirrhosis, drug user General Those with early surgery showed better clinical outcomes than those in the study antibiotics alone but no outcome differences were between surgical techniques Valancius Cervical 15 9 7 12.0 Surgery type Posterior debridement with or without pedicle screw instrumentation, anterior debriden with or without Comorbidities Diabetes mellitus, malignancy, renal insufficiency, chronic back pain, polyarthr immunosuppression, tobacco abuse, alcohol abuse, intravenous drug abuse General Different surgical techniques are all effective when needed		good results.								
Surgery type Early transforaminal lumbar or transversectomy thoracic approach and fusion Comorbidities Diabetes mellitus, renal disease, liver cirrhosis, drug user General Those with early surgery showed better clinical outcomes than those in the study antibiotics alone but no outcome differences were between surgical techniques Valancius Cervical 15 9 7 12.0 Surgery type Posterior debridement with or without pedicle screw instrumentation, anterior debriden with or without Comorbidities Diabetes mellitus, malignancy, renal insufficiency, chronic back pain, polyarthr immunosuppression, tobacco abuse, alcohol abuse, intravenous drug abuse General Different surgical techniques are all effective when needed		Unreported	2-4 weeks	2	0	2	12.0			
Comorbidities Diabetes mellitus, renal disease, liver cirrhosis, drug user Those with early surgery showed better clinical outcomes than those in the study antibiotics alone but no outcome differences were between surgical techniques Valancius Cervical- Lumbosacral Surgery type Posterior debridement with or without pedicle screw instrumentation, anterior debriden with or without Comorbidities Diabetes mellitus, malignancy, renal insufficiency, chronic back pain, polyarthr immunosuppression, tobacco abuse, alcohol abuse, intravenous drug abuse General Different surgical techniques are all effective when needed										
General Those with early surgery showed better clinical outcomes than those in the study antibiotics alone but no outcome differences were between surgical techniques Valancius Cervical- 15 9 7 12.0 Surgery type Posterior debridement with or without pedicle screw instrumentation, anterior debriden with or without Comorbidities Diabetes mellitus, malignancy, renal insufficiency, chronic back pain, polyarthr immunosuppression, tobacco abuse, alcohol abuse, intravenous drug abuse General Different surgical techniques are all effective when needed						Itusion				
conclusion antibiotics alone but no outcome differences were between surgical techniques Valancius 2012 Cervical- Lumbosacral Posterior debridement with or without pedicle screw instrumentation, anterior debriden with or without Comorbidities Diabetes mellitus, malignancy, renal insufficiency, chronic back pain, polyarthr immunosuppression, tobacco abuse, alcohol abuse, intravenous drug abuse General Different surgical techniques are all effective when needed						h ! 4!	-4			
Valancius 2012 Lumbosacral Surgery type Posterior debridement with or without pedicle screw instrumentation, anterior debrident with or without Comorbidities Diabetes mellitus, malignancy, renal insufficiency, chronic back pain, polyarthr immunosuppression, tobacco abuse, alcohol abuse, intravenous drug abuse General Different surgical techniques are all effective when needed							stuay on			
2012 Lumbosacral Posterior debridement with or without pedicle screw instrumentation, anterior debrident with or without Comorbidities Diabetes mellitus, malignancy, renal insufficiency, chronic back pain, polyarthr immunosuppression, tobacco abuse, alcohol abuse, intravenous drug abuse General Different surgical techniques are all effective when needed			e pat no outcome d			· · · · · · · · · · · · · · · · · · ·	12.0			
Surgery type Posterior debridement with or without pedicle screw instrumentation, anterior debrident with or without Comorbidities Diabetes mellitus, malignancy, renal insufficiency, chronic back pain, polyarthr immunosuppression, tobacco abuse, alcohol abuse, intravenous drug abuse General Different surgical techniques are all effective when needed				10	3	'	12.0			
with or without Comorbidities Diabetes mellitus, malignancy, renal insufficiency, chronic back pain, polyarthr immunosuppression, tobacco abuse, alcohol abuse, intravenous drug abuse General Different surgical techniques are all effective when needed			dement with or wit	hout pedicle screy	v instrumentation	anterior de	hridement			
Comorbidities Diabetes mellitus, malignancy, renal insufficiency, chronic back pain, polyarthr immunosuppression, tobacco abuse, alcohol abuse, intravenous drug abuse General Different surgical techniques are all effective when needed	cuigory type									
immunosuppression, tobacco abuse, alcohol abuse, intravenous drug abuse General Different surgical techniques are all effective when needed	Comorbidities	1 1 111								
General Different surgical techniques are all effective when needed										
		Different surgic	al techniques are a	Il effective when ne	eeded					
conclusion	conclusion									

Results

China

A total of 14 patients were studied in China that fit our criteria using 1 stage debridement with a titanium mesh cage filled with implanted autologous bone graft. Whilst there was no treatment failure, relapses or fatalities there were 2/14 (14.2%) patients with postoperative complications³. This technique used in China was effective for eradicating the infection.

Denmark

A total of 117 patients were studied in Denmark that fit criteria. Four different surgical techniques were used: posterior debridement with or without pedicle screw fixation and anterior debridement with or without pedicle screw fixation. In this larger study in their surgical group, there were 22/117 (18.8%)with postoperative complications, 3 who had treatment failure or a relapse of the infection (2.6%) and 7/117 (6.0%) ultimately died either in hospital or during their follow up period with various causes⁴. All these surgical techniques are suitable for treating spondylodiscitis with such low treatment failure, relapse and mortality rates.

Germany

A total of 26 patients were studied in Germany that fit criteria. They were treated using one of 2 techniques. The first technique being a 1 or 2 stage anteriorposterior stabilisation with Vancomycinimpregnated cancellous bone grafts, with or without a vertebral body replacement system⁵. The second technique being posterior stabilisation and interbody fusion using an iliac bone graft⁶. Unfortunately, postoperative complications were not stated in 1 study so could be assumed as no patients but the other reported only 1 patient, so it was 1/26 (5.6%)⁶ postoperative complication rate overall. Relapse or treatment failure was none^{5,6}. The mortality rate was 6 in one study so overall 6/26

 $(23\%)^6$. Ultimately Germany saw relatively high mortality rate with the techniques studied surgical yet postoperative complication, relapse and treatment failure rates^{5,6}. Usually a higher mortality rate would suggest the surgery is inappropriate when there are already techniques available that have less fatalities but one potential reason for this high mortality rate could be because they were all in the same study which was looking at very vulnerable patients in age and comorbidities. This is more suggestive that those particular patients were at risk so skews the results for Germany somewhat.

Taiwan

Three studies suited the criteria providing a total of 142 patients that were studied in Taiwan. They were treated using several surgical techniques: anterior or posterior surgery or combined⁷, anterior debridement and interbody fusion followed by second stage open or percutaneous posterior pedicle screw fixation⁸, early transforaminal lumbar or transversectomy thoracic approach and fusion, anterior radical debridement and fusion and finally anterior procedure with posterior instrumentation and fusion⁹. A 15/142 (10.6%) patients suffered with postoperative complications, 14/142 (9.9%) relapsed or the treatment failed and 10/142 (7.0%) patients died after their surgery⁷⁻⁹. Overall, all of these techniques were effective at eliminating infection with relatively low mortality rates too.

UK

A total of 10 patients were studied in the UK that met the criteria. They were treated using percutaneous suction and irrigation. The study reported zero postoperative complications, no relapses or treatment failure and a 0% mortality rate¹⁰.

USA

A total of 94 patients were studied in the USA that met the criteria. They were treated

using spinal instrumentation with or without antimicrobial irrigation. Postoperatively no complications were present in any patient, 22/94 (23.4%) experienced relapse or treatment failure and no patients died¹¹. This high relapse or failure rate has unclear reasons especially alongside the lack of patients with postoperative complications and no deaths.

Discussion

Lannelongue is thought to be the first doctor to describe spondylodiscitis in 1879¹² but symptoms that have been credited to infection of the spine were noted as early as 1200BC¹³.

Many factors may increase a person's risk susceptibility to developing spondylodiscitis which can be split into patient factors and surgical factors. Patient factors include but are not limited to; increasing age, liver cirrhosis, kidney immunosuppression, mellitus and rheumatic diseases. There are also patient lifestyle factors that include alcoholism and IV drug use but also lifestyle that may contribute to factors development of the above conditions¹⁴. Surgical risk factors include previous spinal surgery and indwelling intravascular lines¹⁴. Epidemiologically, spondylodiscitis affects 4 to 24 people per 1,000,000 people in developed countries¹⁵ with an interesting bimodal age spread with peaks at under 20 years of age and again at around 50-70 years of age¹³. Spondylodiscitis affects many more males with a male to female ratio ranging from 2:1 to 5:1.13

Typically spondylodiscitis is caused by singular bacteria. The most common causative bacterial agent is Staphylococcus aureus closely followed by gram-negative bacteria including Escheria coli. S. aureus typically infects by intrusion cutaneously through wounds¹⁶. Interestingly almost 1/3 of discitis cases are post-operative or following a spinal procedure with no links to specific techniques¹³. These are the

causative agents resulting in pyogenic spondylodiscitis. Other possible aetiologies are granulomatous (encompassing tuberculous, brucellar, fungal) and parasitic although these will not be focused on in this article.

The three main routes for spondylodiscitis development are; haematogenous seeding, spread from adjacent infected sites and direct invasion postoperatively¹¹.

common The most route is the haematogenous seeding via the vertebral arterial supply¹². In adults because their intervertebral discs are avascular and their intraosseous arteries have terminal points, a septic embolus results in infarcted tissue. The resulting infection spread causes spondylodiscitis¹². Posterior spinal elements are rarely affected by this route due to their poor blood supply so when they are involved it is more likely to be other types of spondylodiscitis or an alternative route of the pyogenic type¹². Once the vertebrae and/or disc are infected it can spread to surrounding tissues, the epidural space and nerve roots resulting in bone structural integrity weakening and even destroyed, abscess formation and other tissue destruction¹⁷.

Unfortunately, spondylodiscitis remains difficult to detect due to it's generic clinical presentation, a fact recognised in many articles. Gradual in its onset, it presents as back pain primarily¹⁸ that is worst at night and exacerbated by exercise, percussion locally to infected area, straightening their spine from being at an incline and knee flexion¹⁹. But since so many of the population have low back pain (84 in 100 people experience this at some point in their life and this doesn't even include other regions of the back)²⁰ and 1 in 15 people see their primary care doctor about that back pain, it proves difficult to distinguish the early presentation of spondylodiscitis from the rest of people experiencing less severe causes of their back pain. Additionally, fever might occur although only up to 50% of patients¹², along with several neurological symptoms: sensory loss, weakness and radiculopathy one of which is seen in 1/3 of patients¹⁷. A phenomenon commonly seen is due to spondylodiscitis often having a haematogenous seeding route (when not a post-operative presentation) many signs and symptoms present may be due to the initial infection such as urinary tract infection, skin or soft tissue infection¹⁴.

Such a wide range of unspecific symptoms, not even limited to those mentioned above, leads to an often significant delay in correct diagnosis, as much as up to 6 months¹. Laboratory investigations with an extremely high sensitivity for infection are erythrocyte sedimentation rate (ESR) and C-reactive protein (CRP). Both are found above their reference ranges in over 9/10 cases of spondylodiscitis. But despite these findings, they are not sufficient to identify spinal infection in particular due to lacking specificity as a diagnostic test¹². A test that is amongst the normal haematological screen for infection is the white blood cell count but this isn't a beneficial diagnostic marker in spondylodiscitis due to it being within normal range in over 60% of cases¹⁷, so ESR and CRP are considered more useful. Ascertaining which pathogen is responsible is one of the most beneficial and specific testing due aiding treatment choices and may identify how the infection started. Blood culturing is the first port of call since pyogenic spondylodiscitis commonly has causative agent one haematogenous route. It contains a useful result in 40-70% of cases¹ but the range of positive results could be as wide 25-89% depending on the article.

When blood culturing doesn't yield a useful result, biopsy is undertaken next¹⁸. There are few different types of biopsy but the used primarily techniques in spondylodiscitis CT-guided are biopsy (percutaneous) and spinal biopsy (surgical)¹⁹. However, CT-guided biopsy could be even less successful at identifying the microorganism than blood cultures or may be more helpful as the percentage of positive results ranges from 19% to 100% depending on the study¹². What has been shown though as a more consistent microbiological diagnostic test is the increase in positive results when open or surgical techniques are used to obtain the biopsy as the pathogen detection success rate is as high as 68-93%¹⁹.

Radiological imaging may also beneficial to use in the diagnosis spondylodiscitis as it can rule differentials that are detected, usually by Magnetic Resonance Imaging (MRI)¹⁷ since this has high specificity and accuracy, both over 90%¹⁸. But even when spondylodiscitis is suspected imaging can still be helpful. Even though the infection itself is not detectable the structural effects spondylodiscitis such as inflammation signs like oedema, destruction of the vertebral end-plates, abscess presence¹⁴, and collapse of the disc spaces¹⁹ may be picked up that point toward Spondylodiscitis as the final diagnosis.

Treatment of pyogenic spondylodiscitis can broadly be divided into conservative antimicrobial treatments and surgical intervention¹⁷. The aims of this method are eliminate the causative agents of infection, maintain or increases spinal stability and pain reduction¹². Therapy begins once the pathogen has been successfully identified so an appropriate antibiotic can be selected but it has not been decided what length of antibiotic course is the most effective¹⁹ although duration of antibiotic treatment is extended for patients at risk².

There are no standard guidelines for treating spondylodiscitis since there is such variation depending on the patients' needs² but typically all patients will need antibiotic therapy even if they then go on to have surgery which makes antibiotics a cornerstone in treating spondylodiscitis. However, the antibiotics used need to be

carefully considered due to the intervertebral disc being avascular from the age of 16-21 so antibiotics need to diffuse from a nearby blood vessel. One factor that affects this is charge. The intervertebral disc contains negatively charged groups which creates an electrical gradient so when this is combined with the lack of antibiotics naturally occurring in the intervertebral disc creating a concentration gradient, positively charged antibiotics are more likely to penetrate the disc than negatively charged antibiotics^{20,21}. Alongside the antibiotics, usually where surgical stabilisation is not considered, conservative treatment of analgesia and bed rest or immobilisation is used to take pressure of the affected vertebrae¹⁹.

Those who are put forward for surgery are patients who aren't responding to conservative treatment, those neurological deficits that are progressing, compromised vertebral stability, abscess presence or extensive bony structure damage due to the infection¹⁴. The aim of surgery can be split into two focuses; the removal of infected, damaged or even necrotic tissue, and then the implanting of instruments or fusing bones to support the spine postsurgery to allow normal function. There are several different surgical techniques available to achieve the removal of tissue for spondylodiscitis such as laminectomy, decompression and debridement, all of which can be approached anteriorly or posteriorly. It depends on the patient presentation as to which is used. Other elements that may take place as well include fusion, use of synthesised materials or the patients' own tissue and instrumentation which are all also done anteriorly or posteriorly as well. This whole process may require multiple operations to each side of the spine but sometimes it is just a single surgery 12,14,22.

It is the comparison of success of different surgical technique across countries that will be focussed on in this review. Anterior decompression and debridement is a

common surgery for spondylodiscitis to excise the infected and damaged tissue. This will be followed by a bone graft, cage insertion and/or fusion to provide the stabilisation spine needs²². The stabilisation is often provided by instruments so to reduce the chances of postoperative titanium is used infection and debridement step is accompanied by an 'antibiotic barrier'.' A posterior approach is used in certain situations. For example if multiple segments are involved, posterior stabilisation is recommended to prevent postoperative complications including the graft migrating or deformity developing²². Other uses for posterior approach include lumbar epidural abscess which might also reauire fusion or instrumentation stabilisation and non-complicated thoracolumbar infections²².

The overall mortality rate for pyogenic spondylodiscitis varies between papers but may range from 0-29%^{12,14}. Mortality may be due to age and its co-morbidities¹⁴ or early on in the disease progression sepsis is likely to be the cause¹². Complications due to spondylodiscitis may include lasting neurological deficits (in up to 33% of patients), uncontrollable pain (up to 33% of patients) or relapse of the condition¹².

Evaluation

Strengths of this review include countries such as Taiwan and the USA having sufficiently large cohorts, 142 and 94 respectively. The larger study sample which means more accurate values for the outcome are likely and outliers are less likely to skew the data as much. However, the actual number of studies per country that we reviewed is poor with Taiwan only having 3, Germany having only 2 and the other 4 countries having only 1 each. This suggests the surgical techniques and outcomes may not be representative of each country overall and more studies that fit the inclusion and exclusion criteria should be found to provide more accurate data for each country. Another problem with this review is although the PRISMA guidelines were mostly followed in the deduplication, screening and full text assessment, there was no quality assessment performed on the final studies chosen nor did we check their respective references. Studies could have been used that didn't have enough evidence, poor ethics or variables that were not controlled or accounted Spondylodiscitis represents between 3% and 5% of all cases of osteomyelitis²⁰, it is a rare condition so not many studies are published with large sample sizes that also meet all our criteria so it is difficult to find enough appropriate studies for a review of this type. Spondylodiscitis is a condition with a lot of risk factors that can provide postoperative complications such as diabetes mellitus that extends healing times and increases vulnerability to infection so this could be one factor increasing relapse rates. There are many risk factors that may also skew the outcome of patients, so looking at surgical technique alone may mask these confounding variables.

In conclusion, there is little to no difference surgical outcome when spondylodiscitis across different countries. No surgical technique stood out as more effective with less postoperative problems in any of the studies using the three measurements suggesting that any technique may be appropriate. Therefore, it may be beneficial to study more in depth the other clinical outcome in different countries to further analyse their surgical techniques such as length of hospital stay, neurological deficits and quality of life opposed to only postoperative complication, treatment failure and mortality rates. This may reveal a technique or more that is the most effective and safe. Alternatively, it could be more suitable to compare the surgical techniques themselves or compare the specific centres providing the treatment as it is apparent that surgical techniques varies greatly within the countries so viewing this as a whole could be limiting findings in this review.

Reference

- 1. Homagk L, Marmelstein D, Homagk N, Hofmann GO. SponDT (Spondylodiscitis Diagnosis and Treatment): spondylodiscitis scoring system. J Orthop Surg Res. 2019 Apr; Available from: https://www.ncbi.nlm.nih.gov/pmc/articles/PMC6458762/
- 2. Sobottke R, Seifert H, Fätkenheuer G, Schmidt M, Goßmann A, Eysel P. Current Diagnosis and Treatment of Spondylodiscitis. Dtsch Arztebl Int [Internet]. 2008 Mar;105(10):181–7.
- 3. Li H, Chen Z, Yong Z, Li X, Huang Y, Wu D. Emergency 1-stage anterior approach for cervical spine infection complicated by epidural abscess. Medicine (Baltimore) 2017 Jun 30;96(26).
- 4. Valancius K, Hansen ES, Høy K, Helmig P, Niedermann B, Bünger C. Failure modes in conservative and surgical management of infectious spondylodiscitis. Eur Spine J. 2013 Aug;22(8):1837–44.
- 5. Anagnostakos K, Koch K. Pharmacokinetic Properties and Systemic Safety of Vancomycin-Impregnated Cancellous Bone Grafts in the Treatment of Spondylodiscitis. Biomed Res Int. 2013 [cited 2020 Jul 8]. Available from: https://www.ncbi.nlm.nih.gov/pmc/articles/PMC3730214/
- 6. Hempelmann RG, Mater E, Schön R. Septic hematogenous lumbar spondylodiscitis in elderly patients with multiple risk factors: efficacy of posterior stabilization and interbody fusion with iliac crest bone graft. Eur Spine J. 2010 Oct;19(10):1720–7.
- 7. Lee C-Y, Wu M-H, Cheng C-C, Huang T-J, Huang T-Y, Lee C-Y, Huang J-C, Li Y-Y. Comparison of gram-negative and gram-positive hematogenous pyogenic spondylodiscitis: clinical characteristics and outcomes of treatment. BMC Infect Dis. 2016. Available from: https://www.ncbi.nlm.nih.gov/pmc/articles/PMC5139091.

- 8. Lin T-Y, Tsai T-T, Lu M-L, Niu C-C, Hsieh M-K, Fu T-S, Lai P-L, Chen LL-H, Chen W-J. Comparison of two-stage open versus percutaneous pedicle screw fixation in treating pyogenic spondylodiscitis. BMC Musculoskelet Disord. 2014 Dec 18. Available from: https://www.ncbi.nlm.nih.gov/pmc/articles/PMC4300775/
- 9. Tsai T-T, Yang S-C, Niu C-C, Lai P-L, Lee M-H, Chen L-H, Chen W-J. Early surgery with antibiotics treatment had better clinical outcomes than antibiotics treatment alone in patients with pyogenic spondylodiscitis: a retrospective cohort study. BMC Musculoskelet Disord. 2017 Apr 27;18. Available from: https://www.ncbi.nlm.nih.gov/pmc/articles/PMC5408454/
- 10. Griffith-Jones W, Nasto LA, Pola E, Stokes OM, Mehdian H. Percutaneous suction and irrigation for the treatment of recalcitrant pyogenic spondylodiscitis. J Orthop Traumatol. 2018 Dec; 19(1).
- 11. Arnold R, Rock C, Croft L, Gilliam BL, Morgan DJ. Factors Associated with Treatment Failure in Vertebral Osteomyelitis Requiring Spinal Instrumentation. Antimicrob Agents Chemother. 2014 Feb;58(2):880–4.
- 12. Gouliouris T, Aliyu SH, Brown NM. Spondylodiscitis: update on diagnosis and management. J Antimicrob Chemother. 2010 Nov 1:65(suppl 3):iii11–24.
- 13. Hamdan TA, Chasib RJ, Mssadi AK. Spinal infection chapt.4. Ahmad Kadem Al-Ali Press, Basrah Iraq. 2016.
- 14. Nickerson EK, Sinha R. Vertebral osteomyelitis in adults: an update. Br Med Bull. 2016 Mar 1;117(1):121–38.
- 15. Gentile L, Benazzo F, De Rosa F, Boriani S, Dallagiacoma G, Franceschetti G, Gaeta M, Cuzzocrea F. A systematic review: characteristics, complications and treatment of spondylodiscitis. European Review. 2019. Available from: https://www.europeanreview.org/article/17481
- 16. Liu GY. Molecular Pathogenesis of Staphylococcus aureus Infection. Pediatr Res. 2009;65:71-77.
- 17. Graeber A, Cecava ND. Vertebral Osteomyelitis. In: StatPearls. Treasure Island (FL): StatPearls Publishing; 2020. Available from: http://www.ncbi.nlm.nih.gov/books/NBK532256/
- 18. Marchionni E, Marconi L, Ruinato D, Zamparini E, Gasbarrini A, Viale P. Spondylodiscitis: is really all well defined? European Review. 2019. Available from: https://www.europeanreview.org/article/17494
- 19. Herren C, Jung N, Pishnamaz M, Breuninger M, Siewe J, Sobottke R. Spondylodiscitis: Diagnosis and Treatment Options. Dtsch Arztebl Int. 2017 Dec;114(51–52):875–82.
- 20. Care (UK) NCC for P. Low Back Pain. Royal College of General Practitioners (UK); 2009. Available from: https://www.ncbi.nlm.nih.gov/books/NBK11702/
- 21. Zhu Q, Gao X, Li N, Gu W, Eismont F, Brown MD. Kinetics of Charged Antibiotic Penetration into Human Intervertebral Discs: A Numerical Study. J Biomech. 2016 Sep 6;49(13):3079–84.
- 22. Mavrogenis AF, Megaloikonomos PD, Igoumenou VG, Panagopoulos GN, Giannitsioti E, Papadopoulos A, Papagelopoulos PJ. Spondylodiscitis revisited. EFORT Open Rev. 2017 Nov;2(11):447–61.